Aspiration of foreign body	Version: 2.0	Page 1 of 1
Authors: Dr R Kole / Dr S Sweeney	Authorised by ED Guideline Group	Issue Date: Oct 2014
Revision date: Nov 2016	Q-Pulse ref: YOR-AE-051	

## Aspiration of foreign body guideline

Obtain as clear a history as possible.

- Commonest between 6 months & 3 years
- Sudden onset of stridor/ wheeze/choking/DIB/cough in a well child while eating or playing
- Parental suspicion that child has put something into mouth

If the history suggests FB inhalation, obtain CXR and discuss with ENT, even in the absence of any clinical findings.



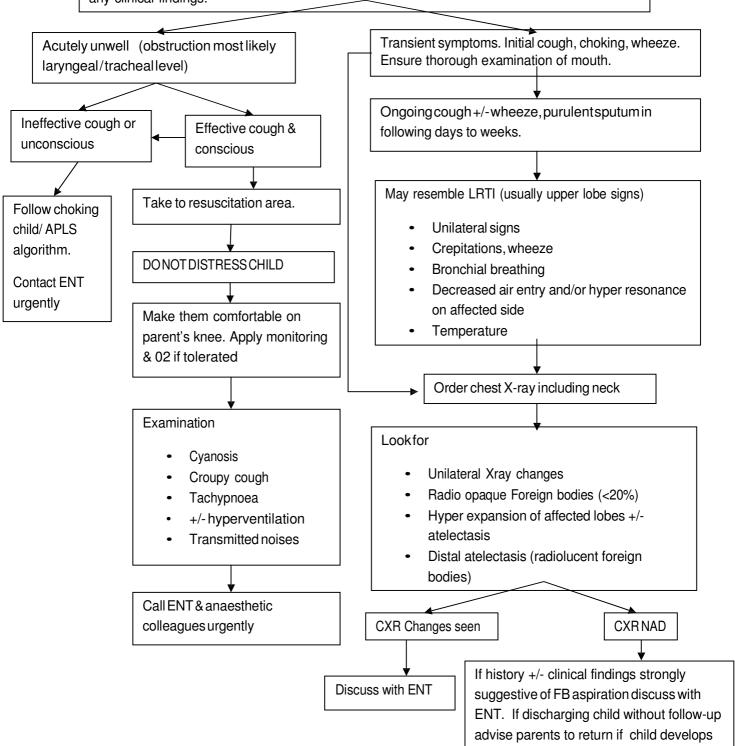

cough/temp/respiratory symptoms